Tongue



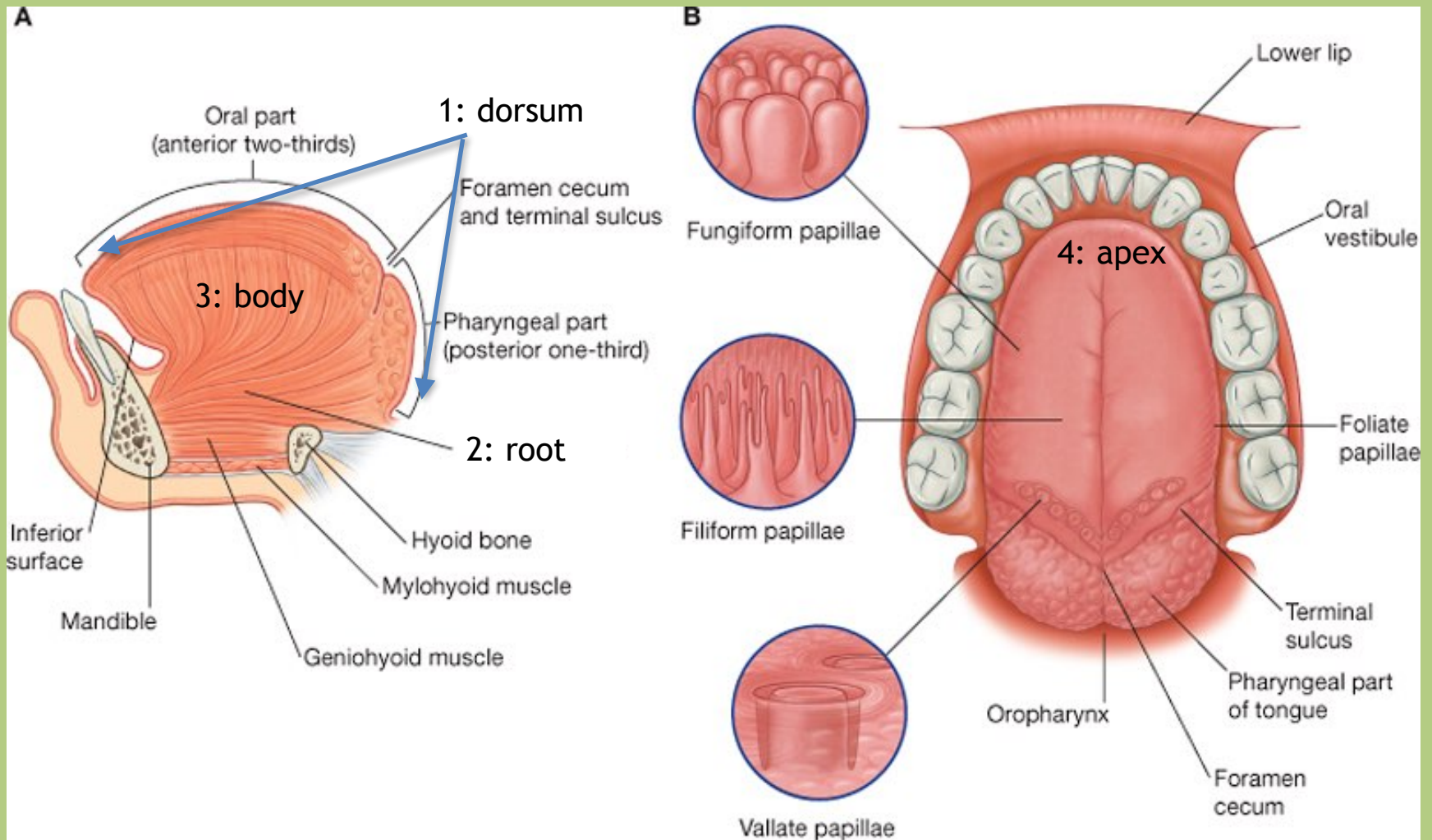

Drake: Gray's Anatomy for Students, 2nd Edition.

Copyright © 2009 by Churchill Livingstone, an imprint of Elsevier, Inc. All rights reserved.

Tongue

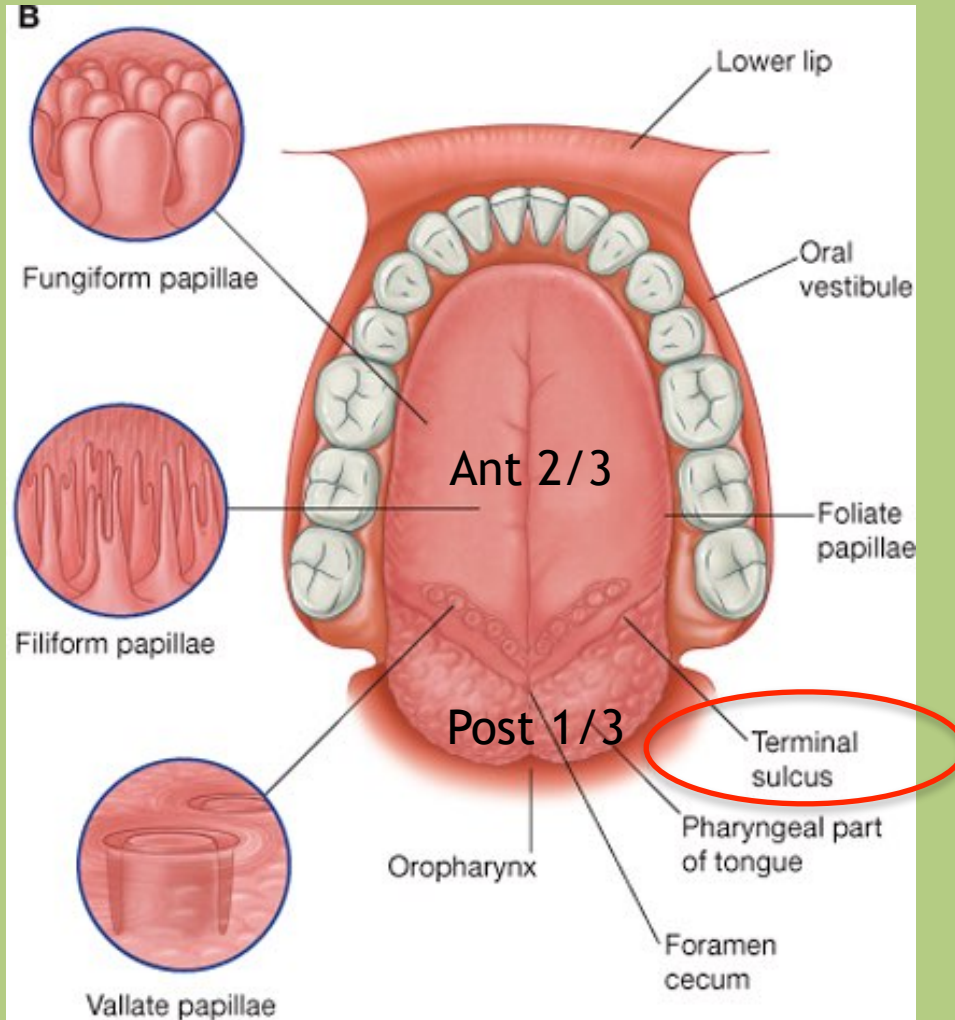

Foramen cecum:

Developmental remnant of the *thyroglossal duct* (for the descent of thyroid gland).

Ant 2/3: papillary part (papillae)
Post 1/3: follicular part (lingual tonsil)

Tongue

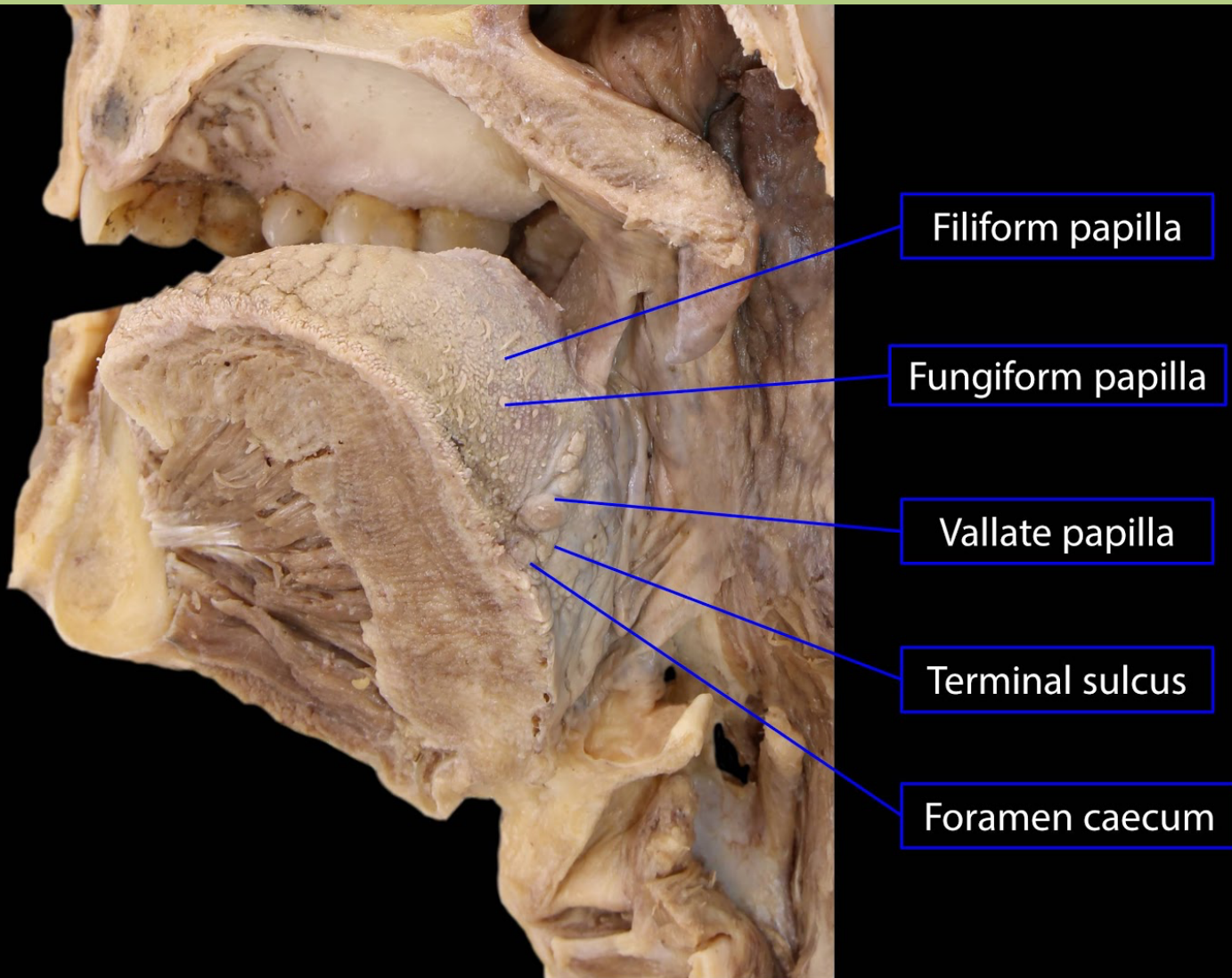

External tongue, posteromedial

Tongue



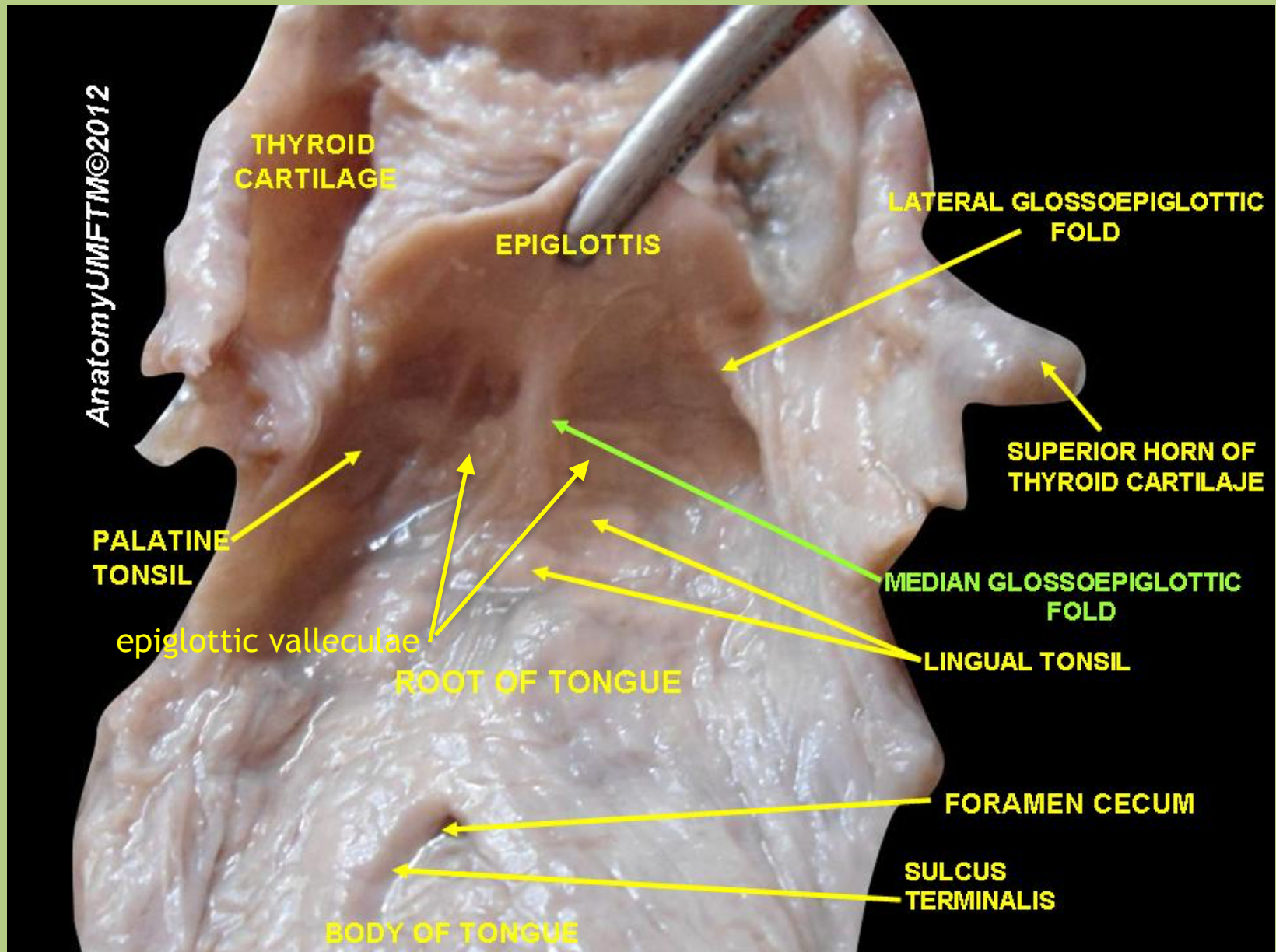

Tongue - muscles (visceral striated)



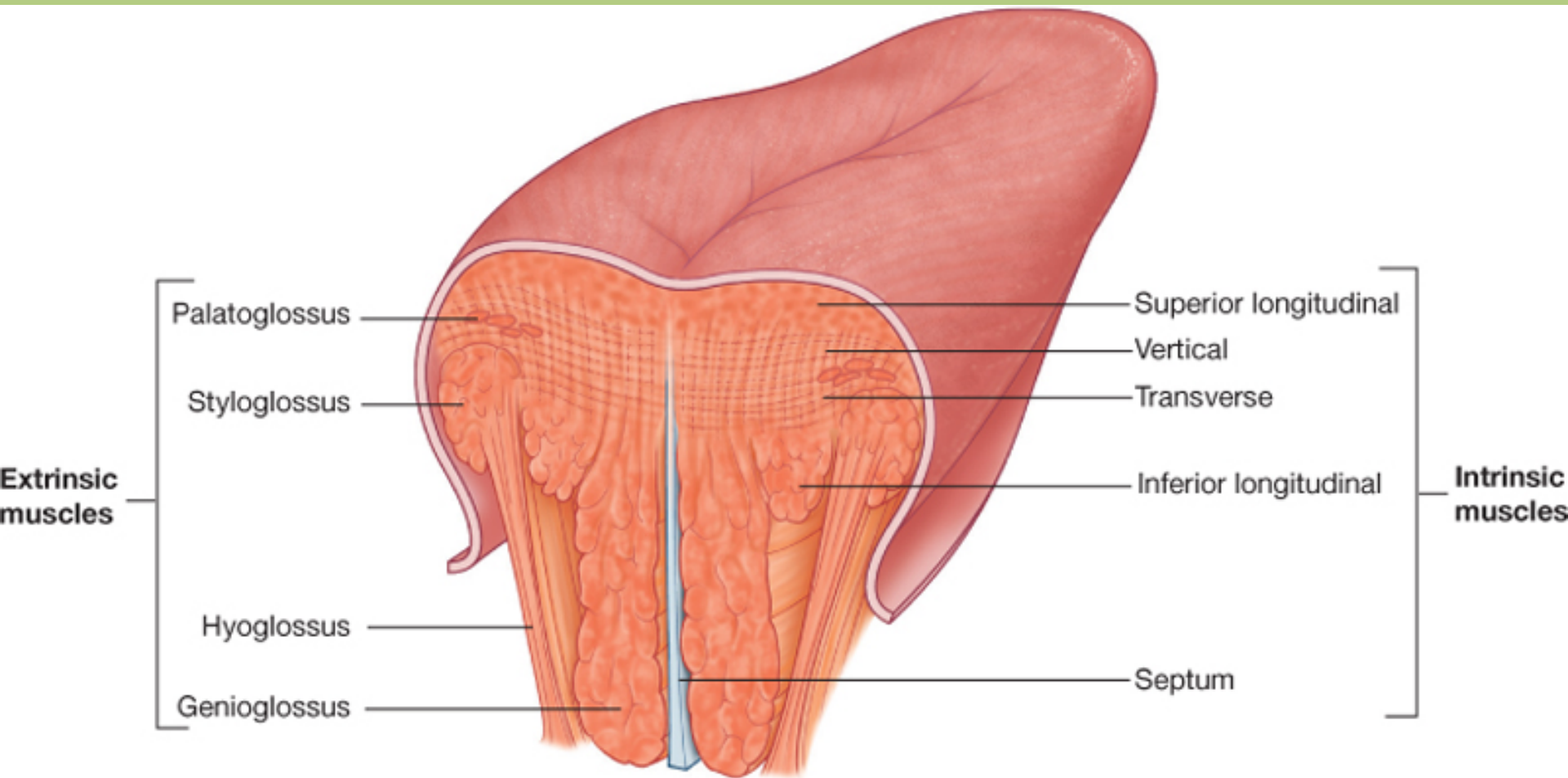

Drake: Gray's Anatomy for Students, 2nd Edition.

Copyright © 2009 by Churchill Livingstone, an imprint of Elsevier, Inc. All rights reserved.

Tongue - muscles



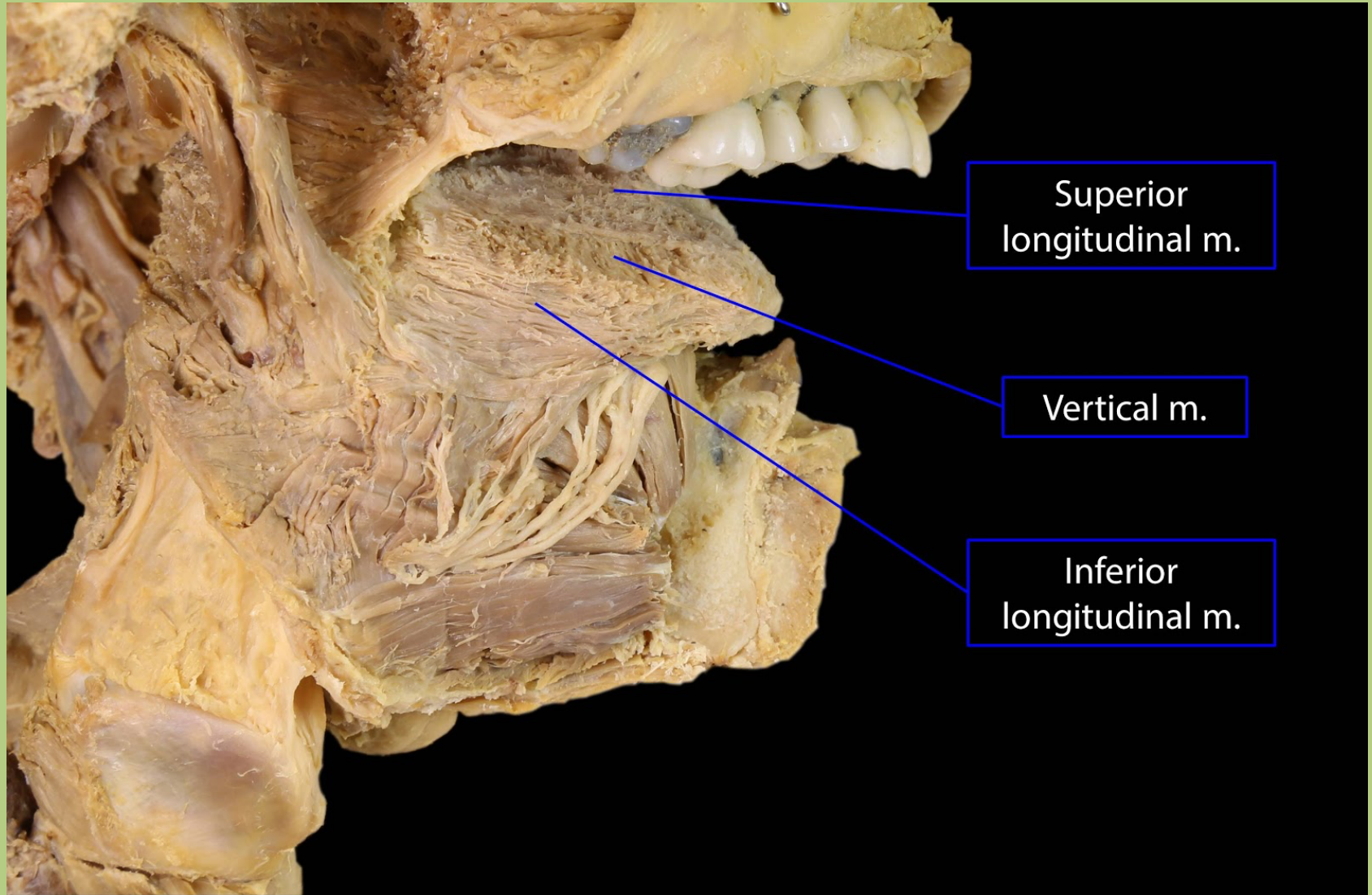

Superior
longitudinal m.

Vertical m.

Inferior
longitudinal m.

Oral cavity proper, medial

Tongue - muscles



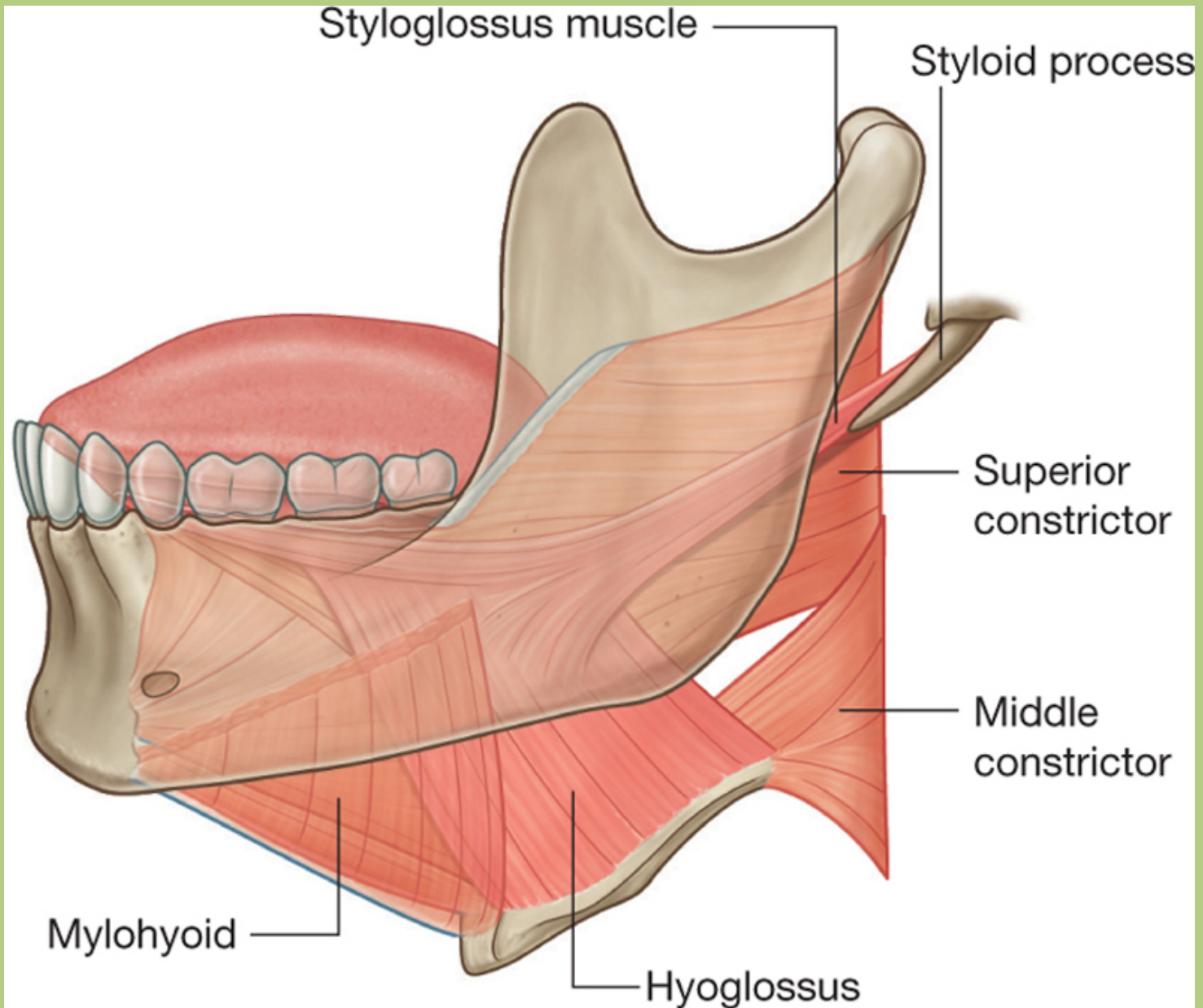

Tongue - muscles

styloglossus



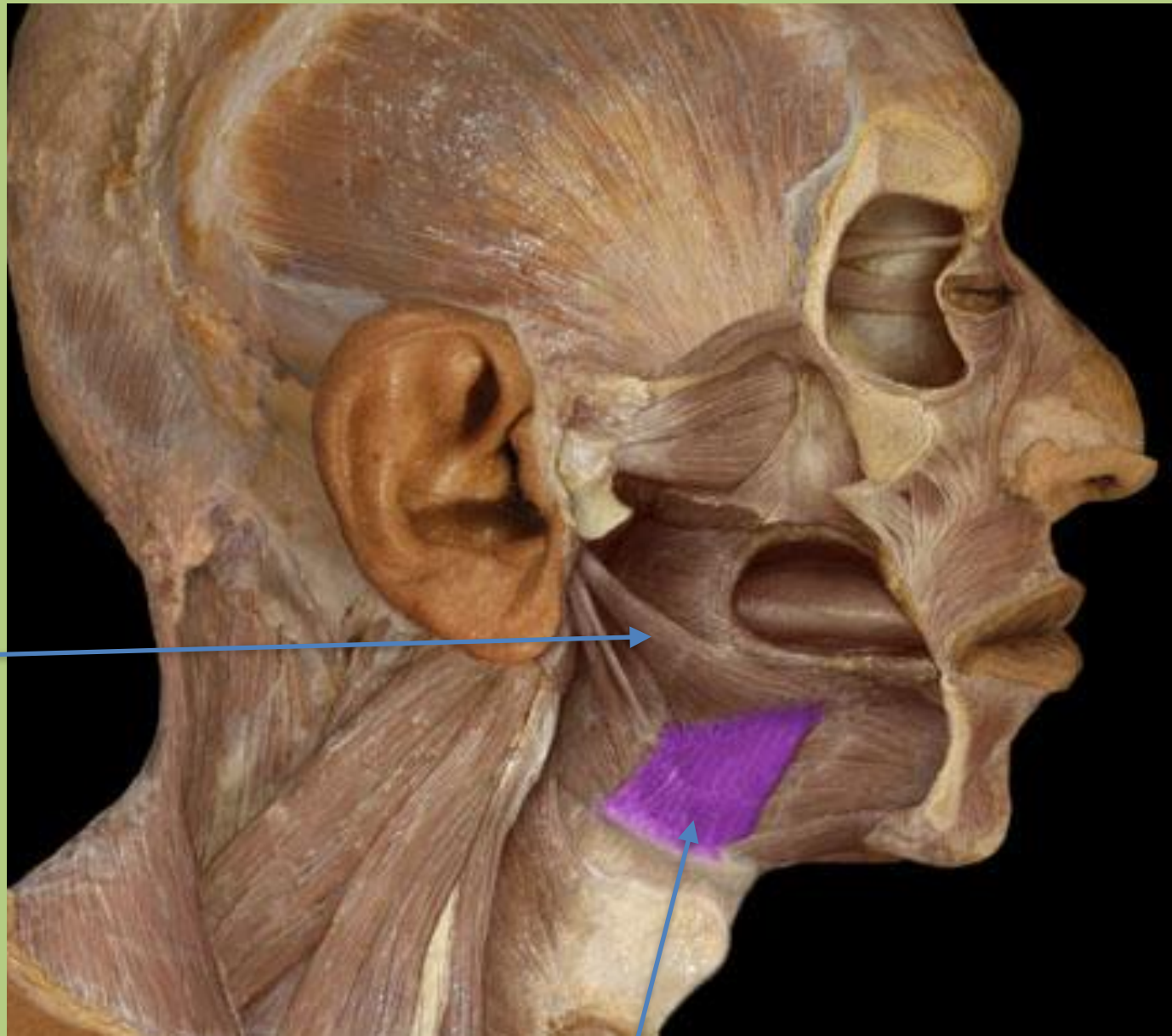

hyoglossus

Tongue - muscles

A



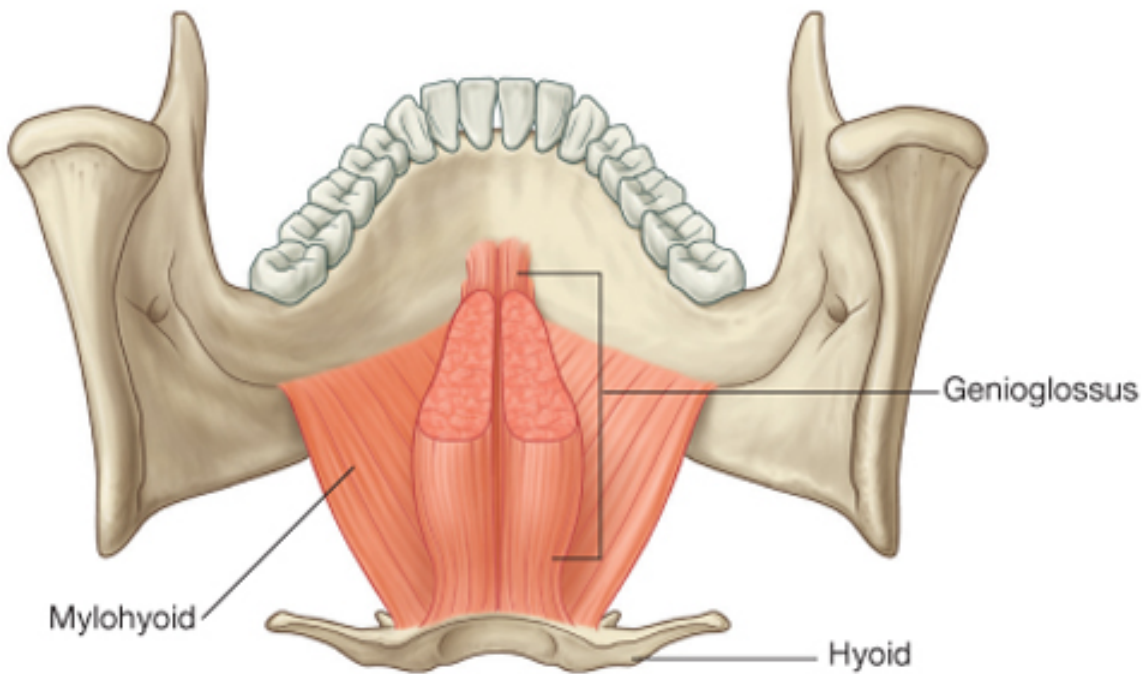

B



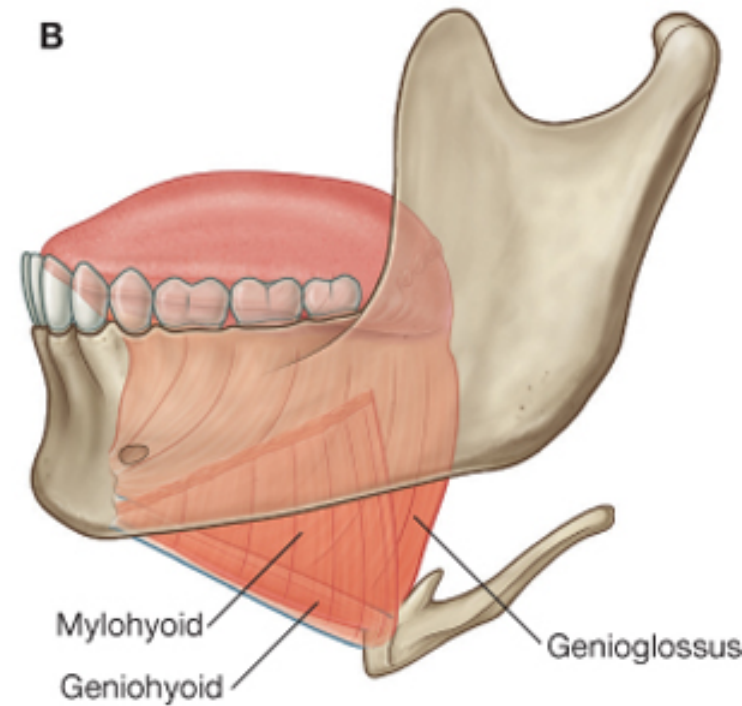

Drake: Gray's Anatomy for Students, 2nd Edition.

Copyright © 2009 by Churchill Livingstone, an imprint of Elsevier, Inc. All rights reserved.

Tongue - muscles

Intrinsic mm. of
tongue

Genioglossus m.

Geniohyoid m.

Mylohyoid m.

Digastric m., anterior belly

Hemisected oral cavity, medial

Tongue - muscles



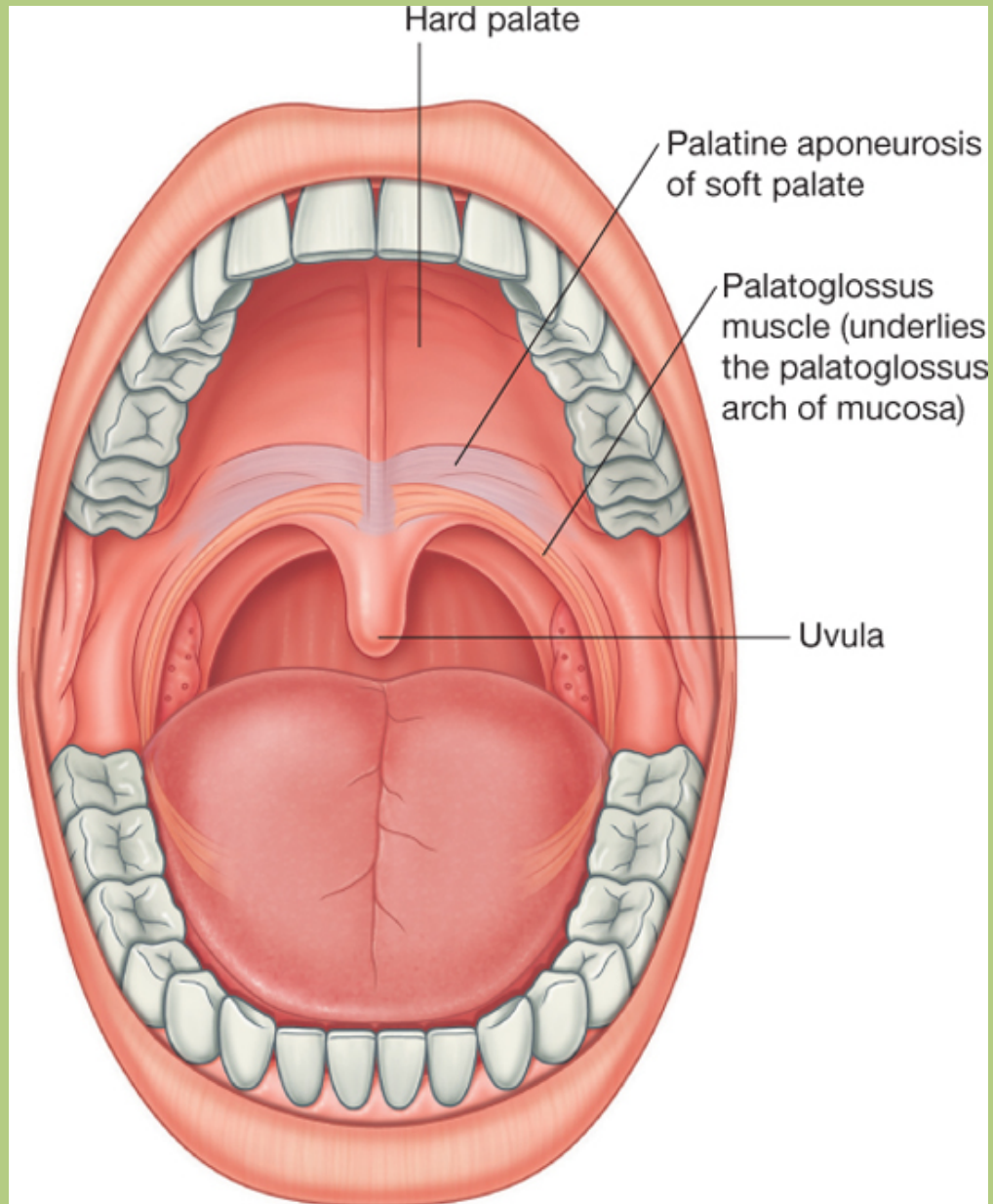

Tongue - muscles



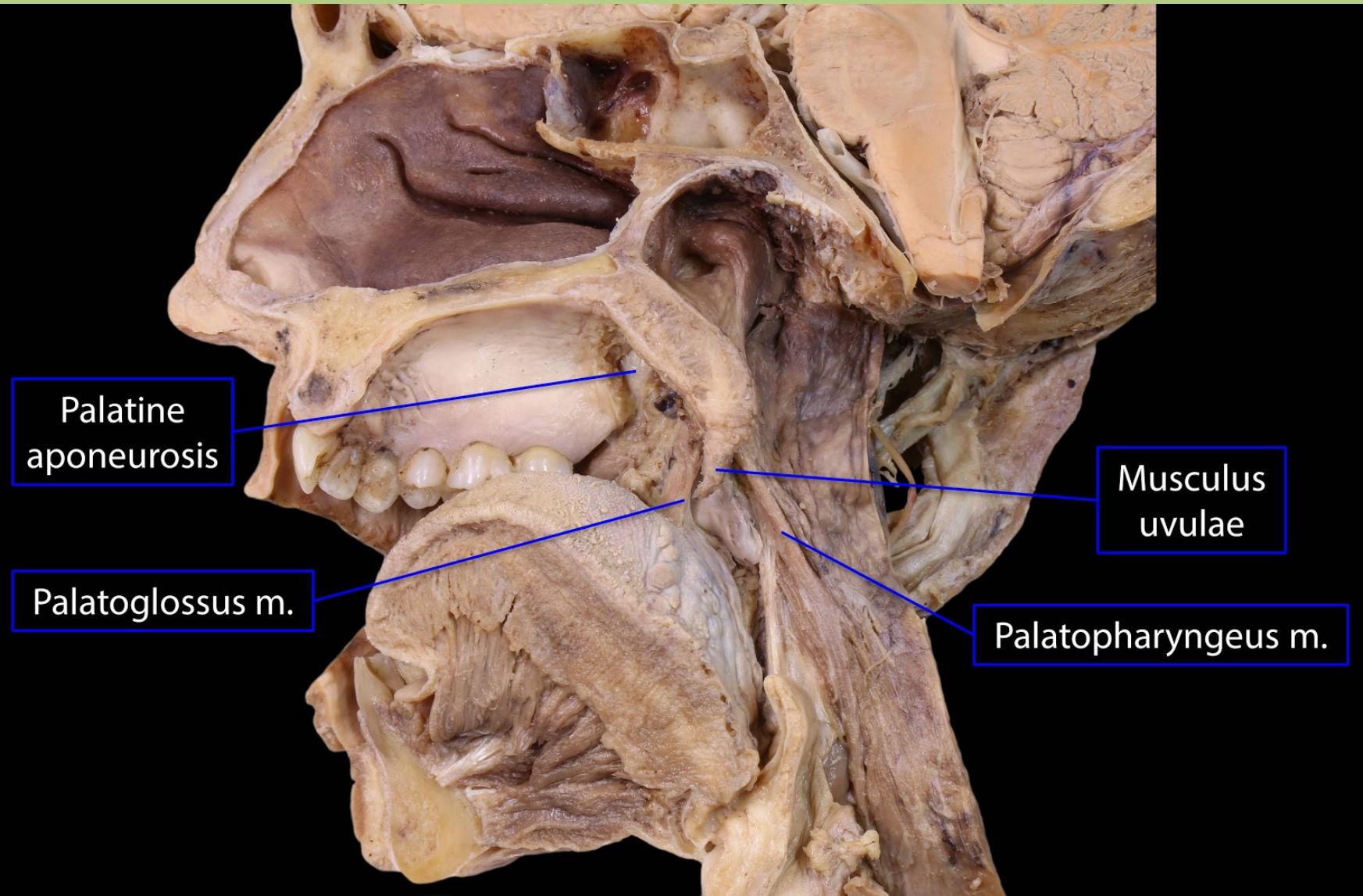

Hemisected head, medial

Tongue - motor innervation

Sensory

Anterior two-thirds (oral)

- general sensation
mandibular nerve [V₃]
via lingual nerve
- special sensation (taste)
facial nerve [VII] via
chorda tympani

Posterior one-third (pharyngeal)

- general and special
(taste) sensation via
glossopharyngeal nerve [IX]



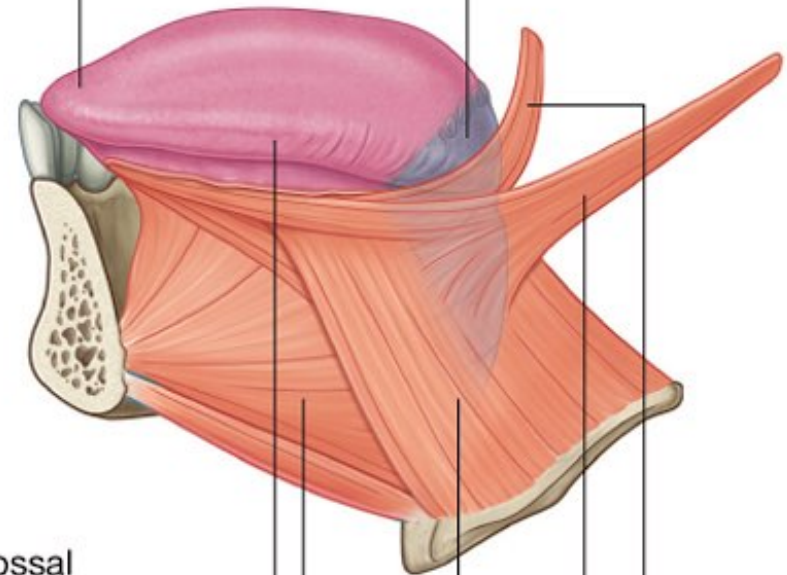

Motor

Hypoglossal
nerve [XII]

Intrinsic muscle

Genioglossus

Hyoglossus

Styloglossus

Palatoglossus – vagus nerve [X]

Tongue - sensory innervation



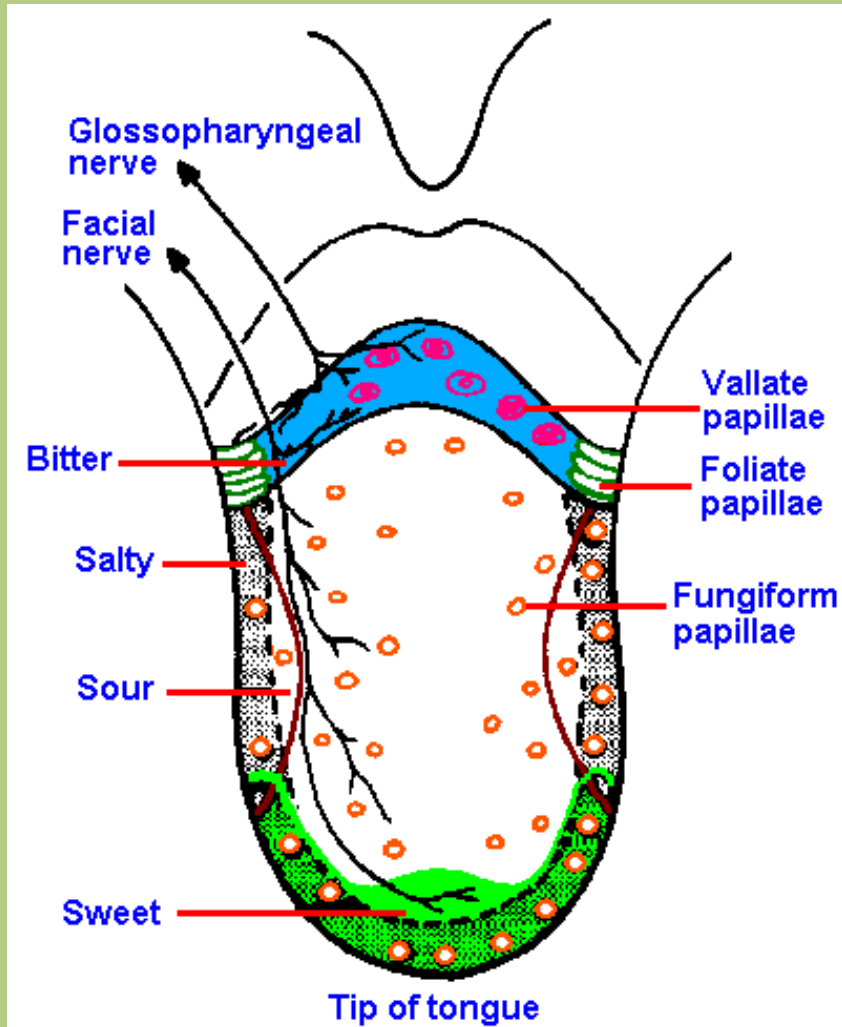

General sensation:

- Anterior two-thirds: lingual nerve (branch of V/3)
- Posterior one-third: glossopharyngeal nerve

Taste sensation:

- Anterior two-thirds: chorda tympani (branch of facial nerve)
- Posterior one-third: glossopharyngeal nerve

Tongue - blood supply



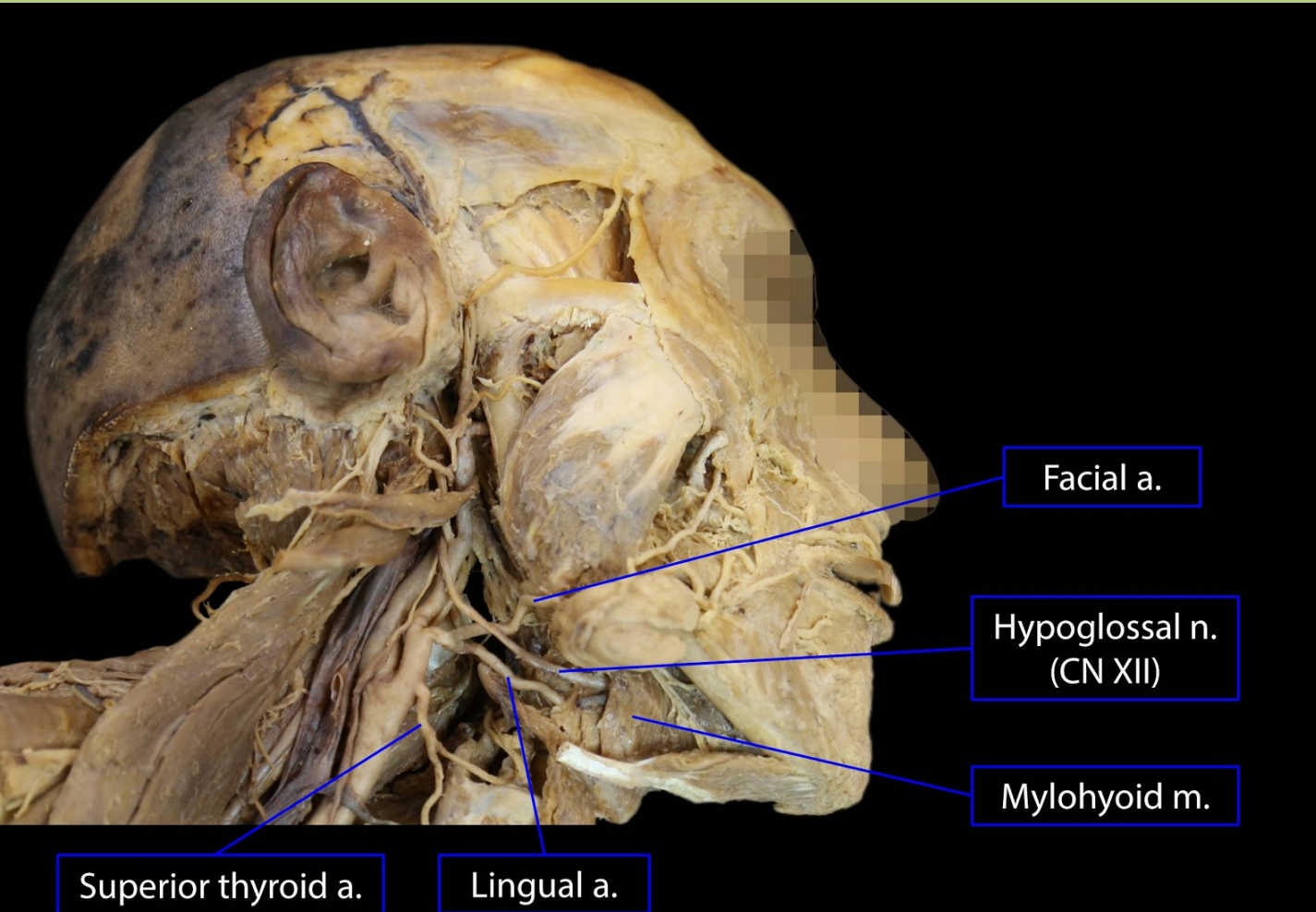

Lingual artery:

- *Deep lingual artery*
- *Sublingual artery*

*Lingual vein →
deep lingual vein
retromandibular vein
internal jugular vein*

Pirogov's triangle

(ideal place to ligate the lingual artery)



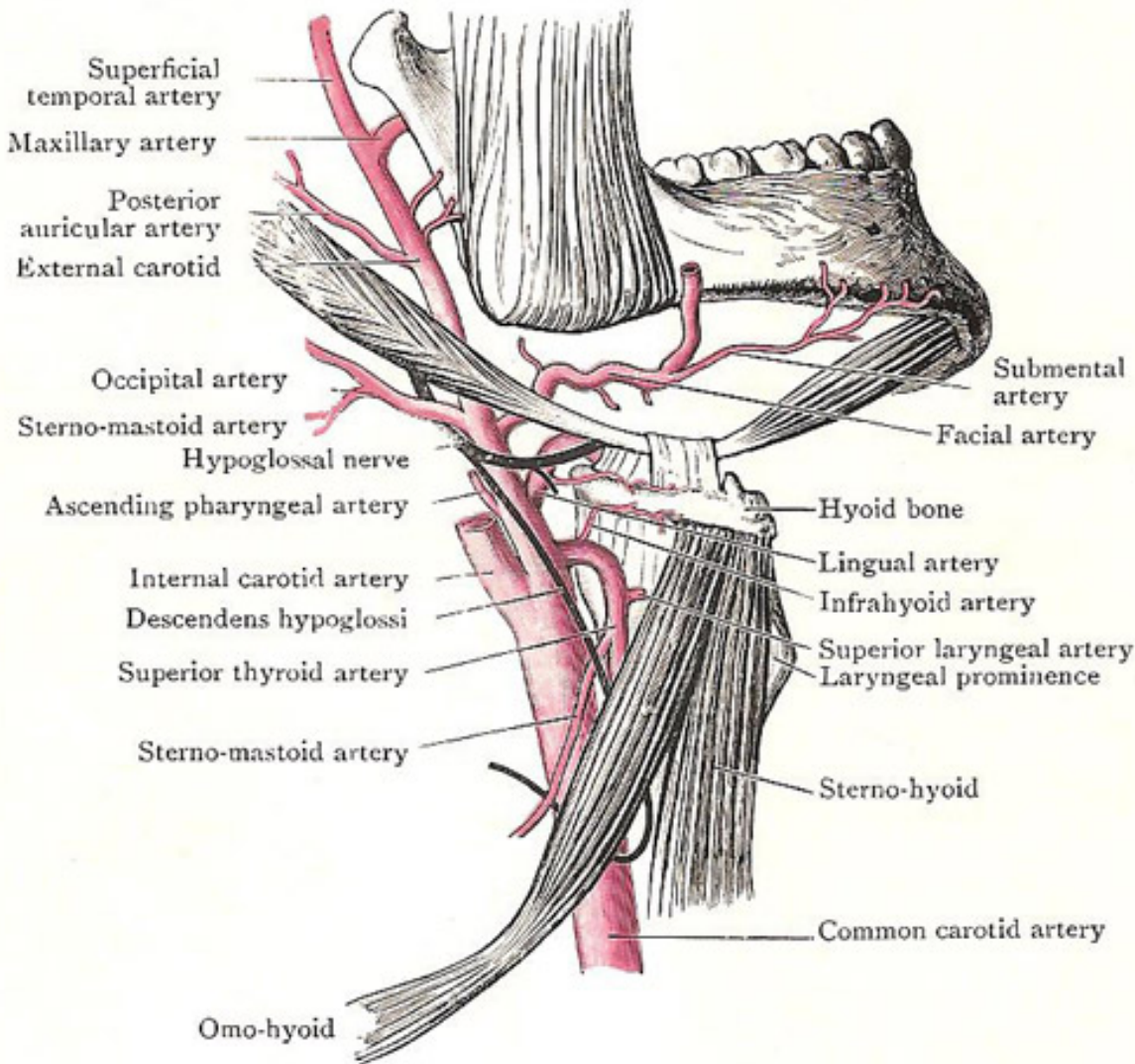

Boundaries:

- *posterior edge of mylohyoid*
- *posterior belly of digastric*
- *hypoglossal nerve*

Content:
lingual artery